

Orthopedic Conditions

1. Child with a limp.
 - a. 4 yrs old – no fever, viral illness 10 days ago
 - b. 5 yrs old – fever, toxic appearing
 - c. 14 yr old football player, overweight
2. Newborn with intumed funny looking feet.



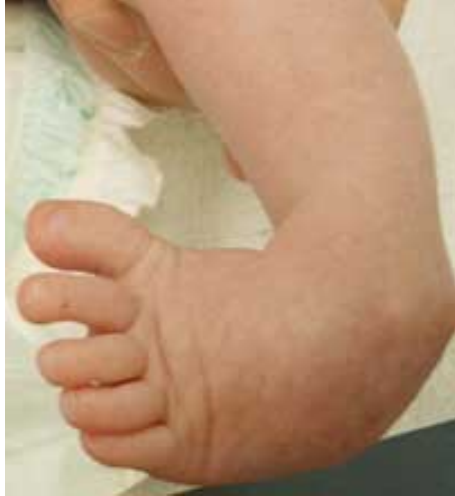

3. Breech born female baby with family history of hip problems.
4. 16 year-old male steps on a nail through gym shoe. Comes to see you 5 days later because of painful sore where nail went in.



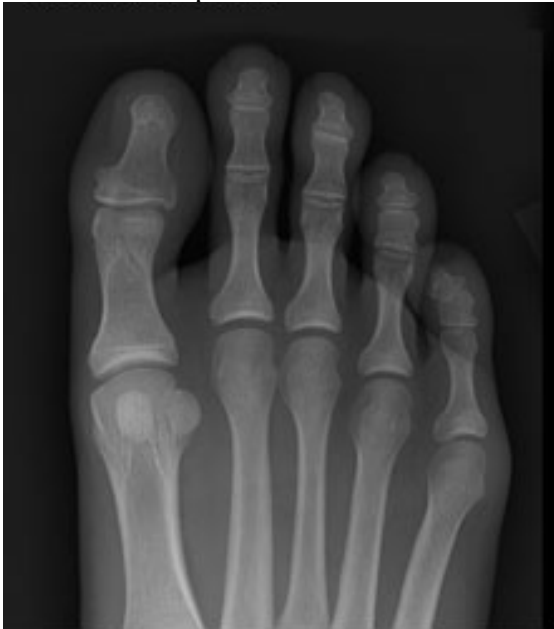

Figure 1

5. 6 month-old with tibia fracture. Parents say the child was walking and fell.
6. 2 yr-old with same fracture. Same story

